M. Hauser, MD¹, M. Roux, MD¹, M. Valerio, MD², R. Meuli, MD¹, J-Y. Meuwly, MD¹

LAUSANNE UNIVERSITY HOSPITAL • DEPARTMENT OF RADIOLOGY¹ • DEPARTMENT OF UROLOGY² • 1011 LAUSANNE,

SWITZERLAND



## Case 7: Rise of PSA level from 2.4 in 2014 to 4.6 in 2016

T2w

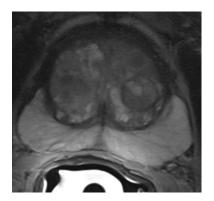

Heterogeneous intermediate signal intensity, « organized chaos »

b-1400

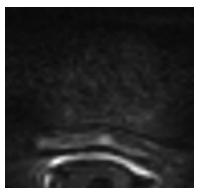

No abnormality

**ADC** 

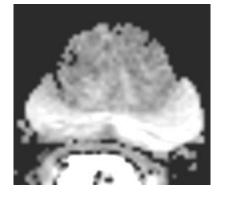

No abnormality

**DCE** 

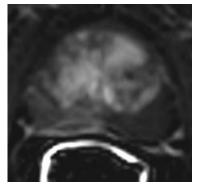

HeterogeneousTZ, uniform high signal PZ → PIRADS v2.0 = 1